CASE REPORTS

"Heartbeat in the head"-An atypical presentation of dural arteriovenous malformation

Shekhawat Ravindra Singh^{*1}, Lim Winston Eng Hoe², Yong Kok Pin¹, Deidre Anne De Silva¹, Sonu Sumit Kumar¹

¹Department of Neurology, National Neuroscience Institute, Singapore General Hospital, Singapore ²Department of Diagnostic Radiology, Singapore General Hospital, Singapore

Received: July 5, 2018	Accepted: October 7, 2018	Online Published: October 24, 2018
DOI: 10.5430/crim.v5n4p19	URL: https://doi.org/10.5430/crim.v	v5n4p19

ABSTRACT

Pulsatile tinnitus is an uncommon presenting symptom and is perceived to be repetitively synchronous with the patient's heartbeat. Prompt recognition of this rare symptom and subsequent early identification of the underlying etiology is essential for timely management to prevent potentially major complications. Here we highlight a case of a middle-aged female who presented with symptom of 'heartbeat in the head' and was later found to have left dural arteriovenous fistula.

Key Words: Pulsatile tinnitus, Dural arteriovenous fistula

1. INTRODUCTION

Pulsatile tinnitus can be best defined as an auditory perception which is repetitively synchronous to the patient s own heartbeat.^[1] There are multiple vascular and non-vascular causes of pulsatile tinnitus. Dural arterial venous fistula (DAVF), arteriovenous malformation and internal carotid stenosis or dissection are important vascular causes while non-vascular causes include glomus tumor, benign intracranial hypertension and anemia.^[2,3] We present a case of DAVF in a middle-aged female who had unique symptom of "heart beat in the head". She was extensively investigated and diagnosed with DAVF (Borden type I) which was managed conservatively.

2. CASE PRESENTATION

A 54-year-old Chinese female presented with report of "heartbeat in the head" for the last three months. It started around the left temporal region and left ear, which was exacerbated by brisk walking and neck flexion or extension movements. Her symptom was progressive, often severe, and did not respond to simple analgesia. There was no prior history of upper respiratory tract infection, trauma, surgery, anemia or oral contraceptive pill usage. On auscultation, a left sided carotid bruit was heard. Her motor power, cerebellar, sensory examination and deep tendon reflexes were normal. Her otoscopy examination findings were unremarkable.

Carotid ultrasound imaging demonstrated turbulent high flow over the left External Carotid Artery (ECA), with accompanying loud pulsatile bruit over the left upper neck to the mastoid region. Further computed tomography angiography (CTA) of the cerebral vessels (see Figure 1) showed larger left ECA caliber compared to the right. In addition, there was asymmetric contrast opacification of abnormally enlarged left tentorial veins, left transverse sinus, left sigmoid sinus, and left internal jugular vein. These findings collectively suggested an underlying dural arteriovenous fistula (DAVF). Digital subtraction angiography (DSA) later demonstrated

^{*}Correspondence: Ravindra Singh Shekhawat; Email: shekhawat.ravindra.singh@singhealth.com.sg; Address: Department of Neurology, National Neuroscience Institute, Singapore General Hospital, Singapore.

a left tentorial and left transverse sinus DAVF draining into the left sigmoid and transverse sinus supplied by multiple arterial feeders, predominantly from the occipital and middle meningeal branches of the left ECA (see Figure 2). Other feeders arising from the right ECA, meningeal branches of the left posterior cerebral and left vertebral arteries were also observed. There was retrograde venous flow with no cortical venous reflux or drainage.

Her imaging findings were consistent with a Borden type I fistula which did not warrant emergent surgical intervention. She was given adequate reassurance and was regularly followed up in the outpatient clinic. Repeated CTA three months later showed reduction in the size of her DAVF.

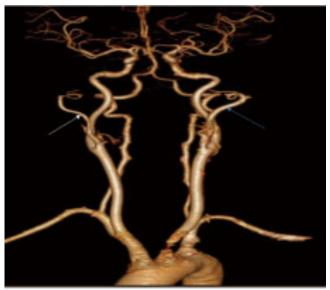

Figure 1. CTA showing larger left ECA caliber (blue arrow) as compared to the right ECA (white arrow).

3. DISCUSSION

One of the vascular cause for pulsatile tinnitus is DAVF. It is a vascular anomaly in which there is an abnormal connection within the dura between meningeal arteries and dural venous sinuses. It accounts for 10%-15% of all intracranial vascular (arteriovenous) malformations.^[4] There is no clear hypothesis behind the formation of DAVF, but prior trauma, tumors, dural venous sinus thrombosis or surgery such as previous craniotomy as well as hormonal alteration during pregnancy or menopause have been known to result in fistula formation.^[5] Detection rate of DAVF as per a Scottish population based study was 0.16 per 10,000 people per year.^[6,7]

DAVF, when symptomatic, can present in many ways. Symptoms usually depend on the location of fistula, size and pattern of venous drainage.^[8–11] Commonly reported symptoms

are pulsatile tinnitus (if the fistula is located just behind the ear, e.g., sigmoid-transverse sinus fistula); chemosis, blurring of vison or even blindness (if fistula is behind the eyes, e.g., cavernous sinus fistula); seizures, paralysis or ataxia (if fistula is large and causing cerebral venous congestion) and myelopathy or tetraplegia (if DAVF draining into perimedullary veins).^[12, 13]

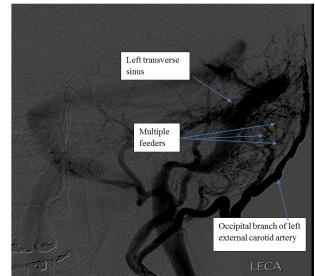

Figure 2. Cerebral digital subtraction angiogram (DSA) demonstrating left tentorial and left transverse sinus DAVF draining into transverse and sigmoid sinus supplied by multiple arterial feeders predominantly from the occipital and middle meningeal branch of left external carotid artery (ECA).

DAVF is often an incidental finding during a routine Magnetic resonance angiogram. In symptomatic cases, initial screening can be done by MRI and MR angiography (MRA) which is recommended with good diagnostic accuracy.^[14] Non-invasive CTA of the head and neck region can be used as an alternative imaging modality for the evaluation of vascular pathology. Despite advancement in imaging modalities digital subtraction angiography (DSA) remains the gold standard modality in diagnosing DAVF.^[15–17] In DSA study, a catheter is introduced through a groin puncture and is directed under x-ray guidance into different arteries to reach the cerebral circulation. DAVF is diagnosed when contrast dye, administered through the catheter, appears in the affected vein via the fistula connection.

Borden and Cognard categorized DAVF into various subtypes on the basis of venous drainage pattern.^[9, 18] Cognard's classification correlates venous drainage patterns with increasingly aggressive neurological clinical course. It divides DAVF into 5 subtypes according to the following features: rection of flow and presence of venous ectasia (see Table 1).

Table 1. Cognard's classification of DAVF

Type I	Confined to sinus, antegrade flow, no cortical venous
	drainage / reflux
Type II	IIa - Confined to sinus, retrograde flow (reflux) into
	sinus, no cortical venous drainage / reflux
	IIb-Drains into sinus with reflux into cortical veins,
	antegrade flow
	II a + b - Drains into sinus with reflux into cortical
	veins, retrograde flow
Type III	Drains directly into cortical veins (not into sinus)
	drainage (40% haemorrhage)
Type IV	Drains directly into cortical veins (not into sinus)
	drainage with venous ectasia (65% haemorrhage)
Type V	Spinal perimedullary venous drainage, associated
	with progressive myelopathy

According to the site of location, presence/absence of cortical venous drainage, Borden divided DAVF into three types (see Table 2).

Table 2. Borden's classification of DAVF

Type I	Anterograde sinus flow and no cortical venous reflux.
Type II	Retrograde sinus flow and cortical venous reflux.
Type III	No flow inside the sinus and exclusive cortical venous reflux.

Cortical venous reflux or drainage pattern is considered to be associated with higher complications such as intracranial haemorrhage. Hence DAVF with no cortical drainage (Borden type I, Cognard types I, IIa) has relatively benign course and risk of haemorrhage is considered low.^[19, 20]

When considering treatment options, endovascular fistula closure is the mainstay of DAVF treatment. It is offered for high grade fistulas (Borden II, III or Cognard IIb, III,

location of fistula, presence of cortical venous drainage, di- IV, V) or low grade fistula with debilitating symptoms.^[20,21] Low grade fistulas (Borden I, Cognard I, IIa) with minimal symptoms are managed conservatively.^[25,26] Fistula closure can be achieved by catheter embolization. In this procedure, agents such as the metal coils, glue-like substances, stents or other devices are used to close the fistula.^[22] If catheter embolization is contraindicated or not feasible, radiation treatment using gamma knife can be used to close the fistula. However, this is a slow treatment and can take months to years to be effective.^[23] Surgery is considered as last option in cases when endovascular approaches have failed or are not feasible. Various surgical options available include direct intraoperative embolization of meningeal vessels, resection of abnormal dura and disconnection of the retrograde leptomeningeal venous drainage.^[24] Close outpatient clinic follow up is advised. Appropriate management approach, should be discussed among a multidisciplinary team which includes neurologist, neurosurgeon and intervention radiologist. The risk and benefits of intervention should be weighed against the expected clinical course of the lesion.

> This case illustrates DAVF, an important etiology of pulsatile tinnitus and its unique presentation as heartbeat in the head. It emphasizes on the importance of carotid vessel auscultation to exclude bruit which may signify an underlying anatomical pathology of carotid vasculature. DAVF should be considered as possible etiology for pulsatile tinnitus when no other obvious cause was found after extensive investigations. Subsequent management depends on location and presence or absence of cortical venous drainage of the fistula. DAVF with no cortical drainage (Borden type I, Cognard types I, IIa) has relatively benign course and can be managed conservatively with a close follow up to monitor progression of fistula.

CONFLICTS OF INTEREST DISCLOSURE

The authors have declared no conflicts of interest.

REFERENCES

- [1] Sjoert AHP, Frederick JAM. Pulsatile Tinnitus: Differential diagnosis and radiologic work up: Current Radiology Reports. 2017; 5(1): 5. PMid:28203490. https://doi.org/10.1007/s40134-017-0 199 - 7
- [2] Jungreis CA. Pulsatile tinnitus from a dural arteriovenous fistula. Ann Otol Rhinol Laryngol. 1991; 100: 951-953. https://doi.org/10 .1177/000348949110001116
- [3] Yardley MP, Knight LC. Extra cranial arteriovenous malformations presenting as pulsatile tinnitus. Br J Clin Pract. 1992; 46: 71-72. PMid:1419562.
- [4] Newton TH, Cronqvist S. Involvement of dural arteries in intracranial arteriovenous malformations. Radiology. 1969; 93: 1071-1078.

https://doi.org/10.1148/93.5.1071

- Brown RD Jr, Wiebers DO, Nichols DA. Intracranial dural arteri-[5] ovenous stulae: Angiographic predictors of intracranial hemorrhage and clinical outcome in nonsurgical patients. J Neurosurg. 1994; 81: 531-538. https://doi.org/10.3171/jns.1994.81.4.0531
- [6] Piippo A, Niemela M, van Popta J, et al. Characteristics and longterm outcome of 251 patients with dural arteriovenous stulas in a de ned population. J Neurosurg. 2013 May; 18(5): 923-934.
- [7] Al-Shahi R, Bhattacharya JJ, Currie DG, et al. Prospective, population-based detection of intracranial vascular mal- formations in adults: the Scottish Intranscranial Vascular Malformation Study (SIVMS). Stroke: A Journal of Cerebral Circulation. 2003 May; 34(5): 1163-1169. PMid:12702837. https://doi.org/10.1161/ 01.STR.0000069018.90456.C9

- [8] Awad IA, Little JR, Akrawi WP, et al. Intracranial dural arteriovenous malformations: Factors predisposing to an aggressive neurological course. Journal of Neurosurgery. 1990; 72: 839-850. PMid:2140125. https://doi.org/10.3171/jns.1990.72.6.0839
- [9] Borden JA, Wu JK, Shucart WA. A proposed classification for spinal and cranial dural arteriovenous fistulous malformations and implications for treatment. J Neurosurg. 1995; 82: 166-79. PMid:7815143. https://doi.org/10.3171/jns.1995.82.2.0166
- [10] Edwards MS, Connolly ES. Cavernous sinus syndrome produced by communication between the external carotid artery and cavernous sinus. Journal of Neurosurgery. 1977 Jan; 46(1): 92-96. PMid:830819. https://doi.org/10.3171/jns.1977.46.1.0092
- [11] Houser OW, Baker HL Jr, Photon AL, et al. Intracranial dural arterio- venous malformations. Radiology. 1972 Oct; 105(1): 55-64. PMid:5057316. https://doi.org/10.1148/105.1.55
- [12] Gaensler EH, Jackson DE Jr, Halbach VV. Arteriovenous stulas of the cervicomedullary junction as a cause of myelopathy: Radiographic findings in two cases. AJNR. American Journal of Neuroradiology. 1990 May; 11(3): 518-521. PMid:2112318.
- Heros RC. Cranial arteriovenous stulas and myelopathy. Journal of Neurosurgery. 2011 Mar; 114(3): 828-829; discussion 829.
 PMid:20540598. https://doi.org/10.3171/2010.3.JNS1036 0
- [14] Furlan AJ, Weinstein MA, Little Jr, et al. Digital subtraction angiography in the evaluation of cerebrovascular disease. Neurologic Clinics. 1983 Feb; (1): 55-72. https://doi.org/10.1016/S073 3-8619(18)31171-X
- [15] Grist TM, Mistretta CA, Strother CM, et al. Time-resolved angiography: Past, present, and future. Journal of Magnetic Resonance Imaging: JMRI. 2012 Dec; 36(6): 1273-1286. PMid:22566099. https://doi.org/10.1002/jmri.23646
- [16] Brant-Zawadzki M, Gould R, Norman D, et al. Digital subtraction cerebral angiography by intraarterial injection: an American Journal of Roentgenology. 1983 Feb; 140(2): 347-353. PMid:6336873. https://doi.org/10.2214/ajr.140.2.347

- [17] Cognard C, Gobin YP, Pierot L, et al. Cerebral dural arteriovenous fistulas: clinical and angiographic correlation with a revised classification of venous drainage. Radiology. 1995; 194: 671. PMid:7862961. https://doi.org/10.1148/radiology.194.3.7862961
- [18] Davies MA, Ter Brugge K, Willinsky R, et al. The natural history and management of intracranial dural arteriovenous fistulae. Part Aggressive lesions. Intervention Neuroradiology. 1997.
- [19] Zipfel GJ, Shah MN, Refai D, et al. Cranial dural arteriovenous fistulas: modification of angiographic classification scales based on new natural history data. Neurosurg Focus. 2009. https://doi.org/ 10.3171/2009.2.FOCUS0928
- [20] Mironov A Selective transvenous embolization of dural fistulas without occlusion of the dural sinus. AJNR Am J Neuroradiol. 1998; 19: 389-91. PMid:9504501.
- [21] Hoh BL, Choudhri TF, Connolly ES Jr, et al. Surgical management of high-grade intracranial dural arteriovenous fistulas: leptomeningeal venous disruption without nidus excision. Neurosurgery. 1998; 42: 796-804, 804–05.
- [22] Toulgoat F, Mounayer C, Tulio Salles Rezende M, et al. Transarterial embolisation of intracranial dural arteriovenous malformations with ethylene vinyl alcohol copolymer (Onyx18) [in French]. J Neuroradiol. 2006; 33: 105-14. https://doi.org/10.1016/S0150-986 1(06)77239-X
- [23] Guo WY, Pan DH, Wu HM, et al. Radiosurgery as a treatment alternative for dural arteriovenous fistulas of the cavernous sinus. AJNR Am J Neuroradiol. 1998; 19: 1081-87. PMid:9672015.
- [24] Collice M, D'Aliberti G, Arena O, et al. Surgical treatment of intracranial dural arteriovenous fistulae: role of venous drainage. Neurosurgery. 2000; 47: 56-66, discussion 66–67. PMid:10917347.
- [25] Gandhi D, Chen J, Pearl M, et al. Intracranial dural arteriovenous fistulas: Classification, imaging findings, and treatment. American Journal of Neuroradiology. 2012; 33: 1007-1013. PMid:22241393. https://doi.org/10.3174/ajnr.A2798
- [26] Strom RG, Botros JA, Refai D, et al. Cranial dural arteriovenous stulae: asymptomatic cortical venous drainage portends less aggressive clinical course. Neurosurgery. 2009; 64: 241-247; 247.